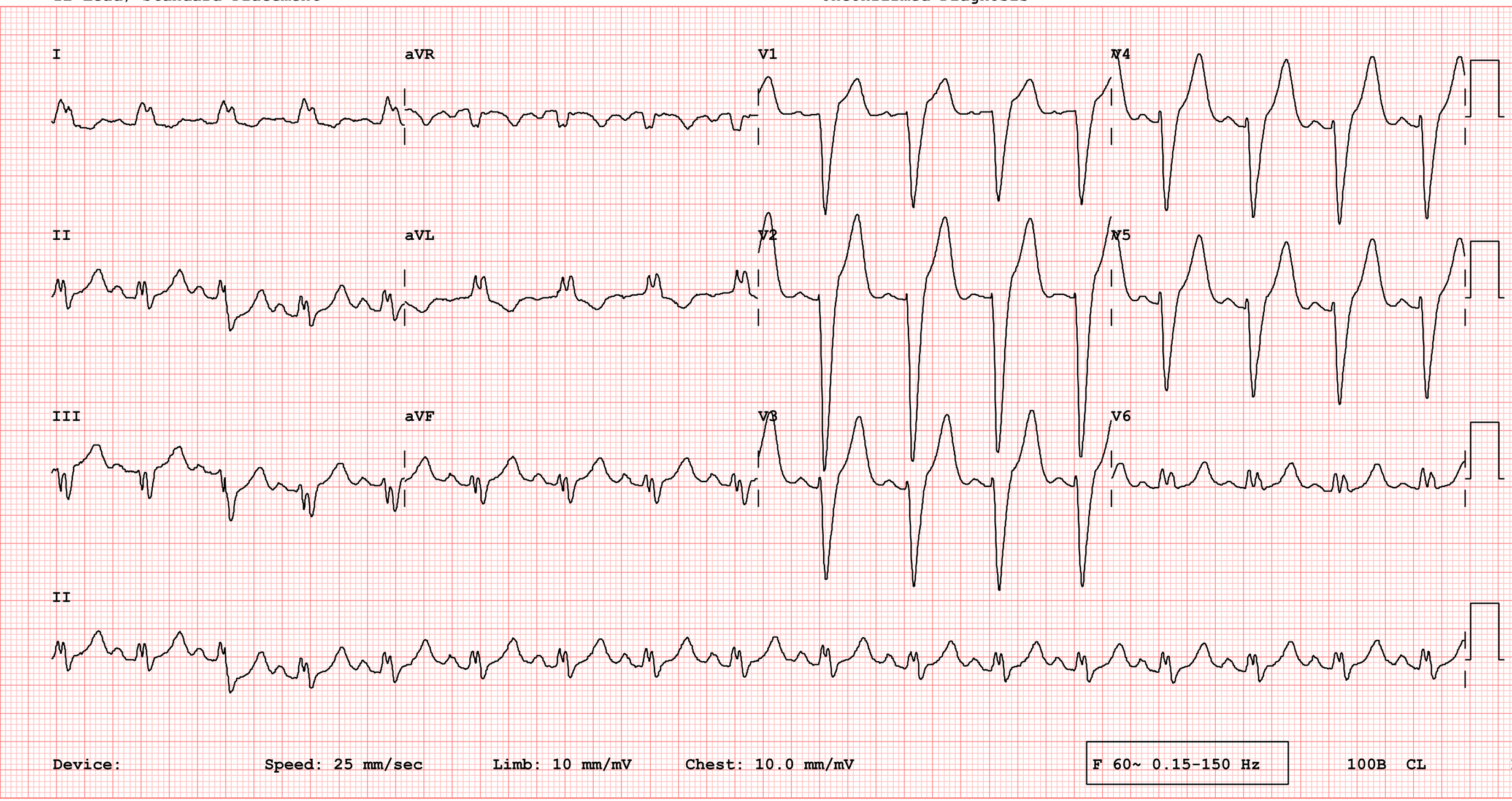
AFSAR 19/11/2022 18:14:45

45 Years Female SRINIVASA HEART CENTRE,HNK,WGL.

Rate	99	. SINUS RHYTHM	normal P axis, V-rate 50- 99
RR	606	. LEFT BUNDLE BRANCH BLOCK	QRSd>120, broad/notched R
PR	165		
QRSD	157		
QT	420		
QTcB	540		
QTcF	496		
--AXIS--			
P	76		
QRS	-11		
T	94		

- ABNORMAL ECG -

12 Lead; Standard Placement Unconfirmed Diagnosis



Device: Speed: 25 mm/sec Limb: 10 mm/mV Chest: 10.0 mm/mV F 60~ 0.15-150 Hz 100B CL P?